



Distinguishing Bronchial Carcinoid from Benign Bronchocele using ⁶⁸Ga-DOTATOC PET/CT Imaging

⁶⁸Ga-DOTATOC PET/BT Görüntüleme Kullanılarak Bronşiyal Karsinoidin Benign Bronkoselden Ayırılması

✉ Akram Al-Ibraheem¹, ✉ Raghad Alhouwari¹, ✉ Baraa Alsyoud², ✉ Ahmed Saad Abdlkadir¹, ✉ Hussam Haddad³

¹King Hussein Cancer Center (KHCC), Department of Nuclear Medicine and PET/CT, Amman, Jordan

²University of Jordan, Department of Radiology and Nuclear Medicine, Division of Nuclear Medicine, Amman, Jordan

³King Hussein Cancer Center (KHCC), Department of Pathology, Amman, Jordan

Abstract

Bronchial carcinoids are low-grade neuroendocrine tumors with slow growth rates and the potential to spread to nearby lymph nodes. Here we present a challenging case of bronchial carcinoid visualized alongside an adjacent benign bronchocele. Chest computed tomography (CT) identified the endobronchial mass with unclear morphological and diagnostic insights. A differential diagnosis of several benign and malignant etiologies was made. Subsequently, an endobronchial biopsy confirmed lung carcinoid. For better evaluation, a ⁶⁸Ga-labeled 1,4,7,10-tetraazacyclododecane-N,N',N'',N'''-tetraacetic acid-d-Phe1-Tyr3-octreotide (⁶⁸Ga-DOTATOC) positron emission tomography/CT (PET/CT) scan was performed. The scan revealed a locally confined endobronchial mass with intense ⁶⁸Ga-DOTATOC expression. Adjacent benign bronchocele was visualized with insignificant ⁶⁸Ga-DOTATOC expression. Histopathological examination of the resected upper lobe confirmed these findings. This case highlights the importance of somatostatin receptor imaging in accurately identifying the extent of carcinoid tumors in the primary, nodal, and metastatic domains.

Keywords: Bronchocele, bronchial carcinoid, diagnostic challenge, ⁶⁸Ga-DOTATOC, somatostatin receptor imaging, PET/CT

Öz

Bronşiyal karsinoidler, yavaş büyüme oranlarına sahip ve yakındaki lenf düğümlerine yayılma potansiyeli olan düşük dereceli nöroendokrin tümörlerdir. Burada komşu benign bronkoselin yanında görüntülenen zorlu bir bronşiyal karsinoid olgusu sunulmaktadır. Bilgisayarlı toraks tomografisi (BT), belirsiz morfolojik ve tanısal bilgilerle endobronşiyal kitleyi tanımladı. Çeşitli benign ve malign etiyolojilerin ayırıcı tanısı yapıldı. Daha sonra endobronşiyal biyopsi akciğer karsinoidini doğruladı. Daha iyi değerlendirme için, ⁶⁸Ga etiketli 1,4,7,10-tetraazasiklododekan-N,N',N'',N'''-tetraasetik asit-d-Phe1-Tyr3-oktreotid (⁶⁸Ga-DOTATOC) pozitron emisyon tomografisi/BT (PET/BT) taraması yapıldı. Tarama, yoğun ⁶⁸Ga-DOTATOC ekspresyonuna sahip lokal olarak sınırlı bir endobronşiyal kitleyi ortaya çıkardı. Komşu benign bronkosel, önemsiz ⁶⁸Ga-DOTATOC ekspresyonuyla görüntülendi. Rezeke edilen üst lobun histopatolojik incelemesi bu bulguları doğruladı. Bu olgu, primer, nodal ve metastatik alanlardaki karsinoid tümörlerin boyutunun doğru bir şekilde belirlenmesinde somatostatin reseptörü görüntülemesinin önemini vurgulamaktadır.

Anahtar kelimeler: Bronkosel, bronşiyal karsinoid, tanısal zorluk, ⁶⁸Ga-DOTATOC, somatostatin reseptörü görüntülemesi, PET/BT

Address for Correspondence: Akram Al-Ibraheem MD, King Hussein Cancer Center (KHCC), Department of Nuclear Medicine and PET/CT, Amman, Jordan

Phone: +96265300460 **E-mail:** akramalibrahim@gmail.com ORCID ID: orcid.org/0000-0002-0978-4716

Received: 17.02.2024 **Accepted:** 10.03.2024 **Epub:** 06.06.2024



Copyright© 2024 The Author. Published by Galenos Publishing House on behalf of the Turkish Society of Nuclear Medicine.
This is an open access article under the Creative Commons Attribution-NonCommercial-NoDerivatives 4.0 (CC BY-NC-ND) International License.

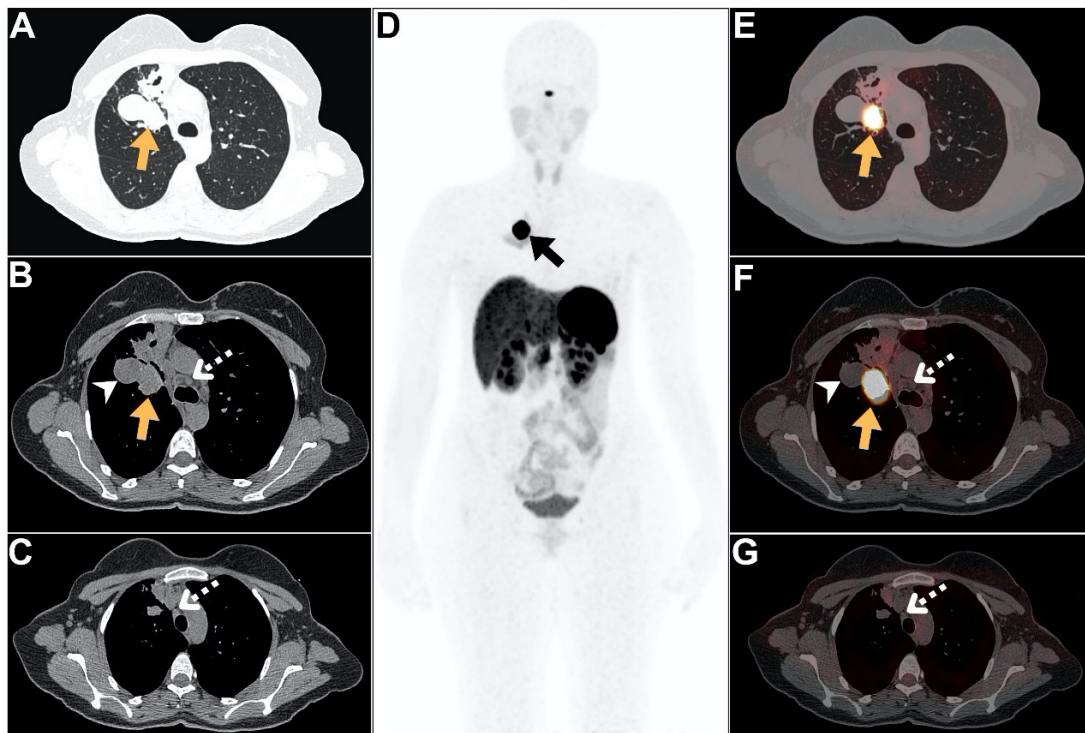

Figure 1. A 36-year-old female presented with progressive, productive cough over the last 2 months. Upon consultation, the patient denies any previous history of medical diseases or surgical operations but reports a positive family history of cancer. Chest computed tomography (CT) revealed a large right peribronchial mass lesion (A, B; arrows), an adjacent cystic density (B, arrowhead), and few prominent mediastinal lymph nodes (B, C, dotted arrows). The differential diagnosis includes endobronchial obstructing tumor, atypical pneumonia, or granulomatous disease. Therefore, an endobronchial biopsy was performed for a definitive diagnosis and revealed evidence of lung carcinoid. Shortly thereafter, the patient was transferred to our cancer center for further examination. For optimal staging prior to surgical intervention, a whole-body ^{68}Ga -labeled 1,4,7,10-tetraazacyclododecane- $\text{N,N',N'',N'''}\text{-tetraacetic acid-d-Phe1-Tyr3-octreotide}$ (^{68}Ga -DOTATOC) positron emission tomography/CT (PET/CT) scan was ordered. The scan identified the right endobronchial mass with intense somatostatin receptor (SSTR) expression (D-F, arrows). The maximum standardized uptake value was 89.2 (D-F, arrows). In addition, the adjacent cystic density demonstrated insignificant SSTR expression, indicating a benign etiology and confirming post-obstructive bronchocele (F, arrowhead). Moreover, few mediastinal lymph nodes with insignificant ^{68}Ga -DOTATOC avidity were concluded to be mostly benign in nature (F, G; dotted arrows). Following a multidisciplinary clinic meeting, the patient underwent a right upper lobectomy with mediastinal lymphadenectomy, which revealed a locally confined 2.5 cm typical carcinoid tumor. The TNM staging was found to be T1cN0 and was labeled as stage IA disease. The patient is doing well after surgery and will undergo the necessary follow-up after that.

Bronchial carcinoids constitute 2% of all pulmonary malignancies (1). These tumors display various clinical, morphological, and biological patterns (1). Bronchial carcinoids may exhibit concurrent bronchocele in proximity (2). Bronchoceles, also termed bronchial mucocoele, are typically benign but may masquerade as part of the primary tumor, leading to disease upstaging (2). CT evaluation alone may complicate precise tumor size determination due to density similarities and proximity (3). Occasionally, cystic malignancies were incorrectly identified by CT as mucocoele or bronchocele (4,5). In such scenarios, SSTR imaging aids in accurate disease diagnosis. This unique case highlights the first instance in which ^{68}Ga -DOTATOC PET/CT discriminated a bronchial carcinoid tumor from a subsequent bronchocele. These findings underscore the important role of SSTR imaging in distinguishing benign bronchocele from endobronchial carcinoid, ensuring precise staging across tumor, nodal, and metastatic domains.

Ethics

Informed Consent: Informed consent was obtained from the patient.

Authorship Contributions

Surgical and Medical Practices: A.A.-I., R.A., B.A., A.S.A., H.H., Concept: A.A.-I., R.A., B.A., A.S.A., Design: A.A.-I., R.A., B.A., Data Collection or Processing: A.A.-I., R.A., B.A., H.H., Analysis or Interpretation: A.A.-I., A.S.A., H.H., Literature Search: R.A., A.S.A., Writing: A.A.-I., A.S.A.

Conflict of Interest: No conflicts of interest were declared by the authors.

Financial Disclosure: The authors declare that this study has received no financial support.

References

1. Araujo-Castro M, Pascual-Corrales E, Molina-Cerrillo J, Moreno Mata N, Alonso-Gordoa T. Bronchial Carcinoids: From Molecular Background to Treatment Approach. *Cancers (Basel)* 2022;14:520.
2. Kakarla B. Bronchocele, a common but underrecognized condition: a systematic review. *Monaldi Arch Chest Dis* 2022;93(1).
3. Yadav V, Rath V. Bronchial carcinoid with bronchocele masquerading as Scimitar syndrome on chest radiograph. *Radiol Case Rep* 2021;16:710-713.
4. Sandhu FA, Martuza RL. Craniofacial hemangiopericytoma associated with oncogenic osteomalacia: case report. *J Neurooncol* 2000;46:241-247.
5. Shikhare SN. Imaging of Thoracic Malignancies. *Thoracic Imaging*. 2019:101-146.